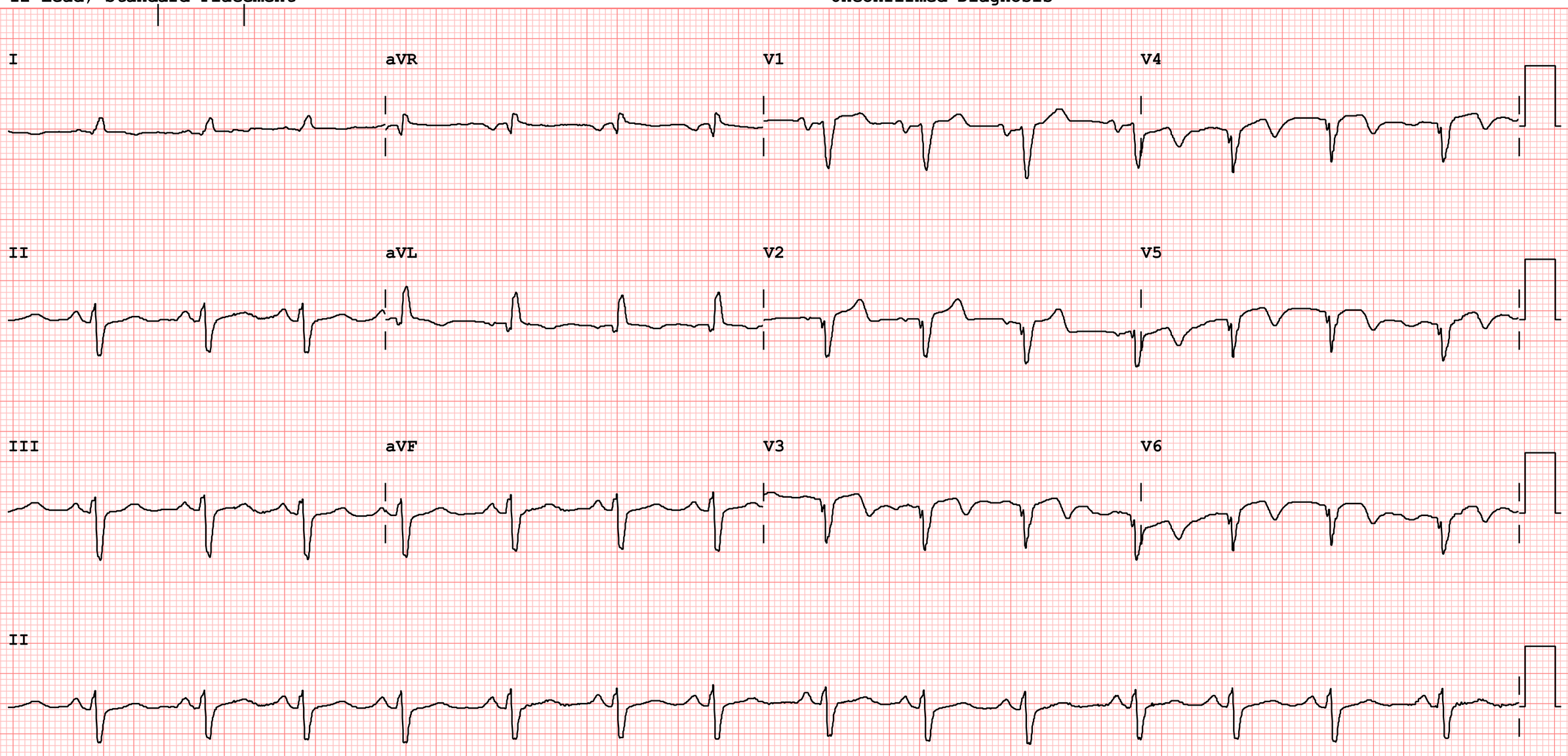
POLU ILAIAH 16/08/2024 11:29:05

65 Years Male SRINIVASA HEART CENTRE,HNK,WGL.

Rate	88	. SINUS TACHYCARDIA.....rate> 99
RR	682	. MULTIFORM VENTRICULAR PREMATURE COMPLEXES.....short R-R, variable morphology
PR	154	. PROBABLE LEFT ATRIAL ENLARGEMENT.....P >50mS, <-0.10mV V1
QRSD	114	. LEFT ANTERIOR FASCICULAR BLOCK.....axis(240,-40), init forces inf
QT	377	. ANTEROLATERAL INFARCT, AGE INDETERMINATE.....Q >35mS, flat/neg T, V3-V6,I,aVL
QTcB	457	
QTcF	428	
--AXIS--		
P	80	
QRS	-64	
T	93	

- ABNORMAL ECG -

12 Lead; Standard Placement Unconfirmed Diagnosis



Device: Speed: 25 mm/sec Limb: 10 mm/mV Chest: 10.0 mm/mV F 60~ 0.15-150 Hz 100B CL P?